www.jchr.org

JCHR (2024) 14(2), 2966-2972 | ISSN:2251-6727



Sugammadex – Reversal of Profound Neuromuscular Blockade in Laparoscopic Surgery

M. Bastina Jenoffia¹, Vinodh Vani², G. Nevetha Priyadarshini³, B. C handravathi^{4*}

¹MD in Anaesthesiology, Assistant Professor, Department of Anaesthesiology, Tagore Medical College and Hospital
 ²MD in Anaesthesiciogy, Associate Professor, Department of Anaesthesiology
 ³MD in Anaesthesiology, Assistant Professor, Department of Anaesthesiology
 ⁴DNB in Anesthesiology ,Senior Resident, Department of Anaesthesiology

(Received: 07	January 2024	Revised: 12 February 2024	Accepted: 06 March 2024)		
KEYWORDS	Abstract	1 1 1 1 1 1 1	1.1 4 4		
a 1		gammadex is a modified γ-cyclodextrin			
Sugammadex,	nondepolarizing i	neuromuscular blocking agents. Method	lology- This interventional trial will be		
Laparoscopic	commenced after	ethical committee approval in Tagore	e Medical College and Hospital. This		
Surgery,	interventional tria	al was commenced after Institutional eth	ical committee approval (Ref No: IEC		
Rocuronium	No: 03/NOVEMI	BER /2023) in Tagore Medical College a	and Hospital. Written informed consent		
	obtained from patients before starting the study. A total number of 30 patients of ASA 1,2 between				
	Age-18 - 60 yea	ars, undergoing laparoscopic surgery, w	villing to participate in the study was		
	selected. Results-	Around 43.3% subjects belonged to age	group 20-30 years, 16.6% subjects from		
	age group 31-40	years, 26.6 % from age group 41-50 yea	rs, and 13.3% subjects from age group		
	51-60 years. Am	ong all patients, 12 males and 18 we	re females. Conclusion- Laparoscopic		
	surgeries under I	ONMB/LAIP procedure is feasible and sat	fe with lower incidence and severity of		
	STP and high sur	geons' satisfaction.			

Introduction

Sugammadex is a modified y-cyclodextrin, which promptly reverses the steroidal nondepolarizing neuromuscular blocking agents. Although previous studies have reported a sudden increase in bispectral index (BIS) values after sugammadex reversal of neuromuscular blockade, many studies have supported that BIS increases are likely to be influenced by increased electromyography (EMG) activity following sugammadex administration, rather than true arousal. However, unexpected and sudden arousal after sugammadex use baffles clinicians, and further investigation of the effect of sugammadex on arousal is required. Recent studies have reported that sugammadex can encapsulate other drugs, such as propofol and remifentanil, in addition to non-steroidal neuromuscular blockers.1

Laparoscopic surgeries are becoming popular for abdominal and pelvic surgeries.^{1,2} But high intraabdominal pressure induced in laparoscopic surgeries due to pneumoperitoneum affects ventilation and hemodynamic stability.^{3,4,5} Deep neuromuscular blockade (DNMB) lowers intra-abdominal pressure (LAIP) and improves the outcome of laparoscopic surgeries, but it is associated with risk of post operative residual curarization.^{7,8} Sugammadex potent and specific antagonist of aminosteroids non-depolarizing muscle relaxants can effectively reverse.^{9,10} Rocuronium induced neuromuscular blockade without residual muscle relaxation. In this study, we evaluate the efficacy of sugammadex as reversal for patients undergoing laparoscopic surgery with rocuronium.^{11,12}

Methodology

This interventional trial will be commenced after ethical committee approval in Tagore Medical College and Hospital. This interventional trial was commenced after Institutional ethical committee approval (Ref No: IEC No: 03/NOVEMBER /2023) in Tagore Medical College and Hospital. Written informed consent obtained from patients before starting the study. A total number of 30 patients of ASA 1,2 between Age-18 - 60 years, undergoing laparoscopic surgery, willing to participate in the study was selected. Patient was shifted to OT, connected to standard monitors, Patient will be premedicated with injection glycopyrrolate 10mcg/kg IV, injection midazolam 0.1mg/kg IV, injection fentanyl 2 mcg /kg IV. Patient will be induced with injection propofol 2mg/kg IV, paralysed with injection rocuronium 0.6mg/kg IV and intubated with endotracheal tube of appropriate size. Anaesthesia maintained with oxygen 2L/min, nitrous oxide 3L/min, sevoflurane 2 %, injection

www.jchr.org

JCHR (2024) 14(2), 2966-2972 | ISSN:2251-6727



rocuronium 0.15 mg/kg IV. At the end of the surgery, injection emeset 0.15mg/kg IV given, injection dexamethasone 0.15mg/kg IV given. Sugammadex was administered, with neuromuscular monitoring (post – tetanic counts 1-2 -injection sugammadex 4mg/kg IV and Train of four count ≥ 2 - injection sugammadex 2mg/kg IV),

Time taken for complete recovery from muscle relaxant indicated by neuromuscular monitoring with train of four > 0.9 was noted, hemodynamics monitoring was done after administration of sugammadex for 24 hours and

watched for any adverse effects if any and manage accordingly

Results

The present study was undertaken to evaluate the efficacy of Sugammadex as reversal for patients undergoing laparoscopic surgery with rocuronium in 30 consecutive cases. Around 43.3% subjects belonged to age group 20-30 years, 16.6% subjects from age group 31-40 years, 26.6 % from age group 41-50 years, and 13.3% subjects from age group 51-60 years. Among all patients, 12 males and 18 were females included in the study as shown in table 1.

Age (Years)	Number	Percentage (%)		
20-30 years	13	43.3		
31-40 years	5	16.6		
41-50 years	8	26.6		
51-60 years 4		13.3		
Gender		I		
Male	12	40		
Female	18	60		

Table	1: I	Distribution	of	patients	based	on	the	age	and	gender	,

Fig 1: Distribution of patients based on the age

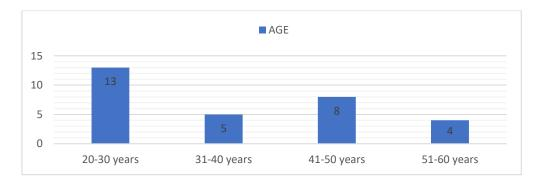

Table 2: Distribution of patients based on Diagnosis

Diagnosis	Frequency	Percent	
Acute Appendicitis	13	43.3	
Cholelithiasis	8	26.7	
Fibroid Uterus	1	3.3	
Left Ovarian Cyst	2	6.7	
Multiple Gall Bladder Polyp	1	3.3	

www.jchr.org

JCHR (2024) 14(2), 2966-2972 | ISSN:2251-6727



Subacute Appendicitis Umbilical Hernia	2	6.7 6.7
Total	30	100.0

Table 3: Distribution of patients based on Procedure

Procedure	Frequency	Percent
Laparoscopic Appendectomy	15	50.0
Laparoscopic Cholecystectomy	9	30.0
Laparoscopic Hernioplasty	2	6.7
Laparoscopic Left Ovarian Cystectomy	2	6.7
Laparoscopic Right Ovarian Cystectomy	1	3.3
Laproscopic Assisted Vaginal Hystrectomy	1	3.3
Total	30	100.0

Table 4: Distribution of patients based on Time of Onset

Time of Onset	Frequency	Percent	
2 minutes 10- 30 seconds	8	26.6	
2minutes 31-40 seconds	5	16.6	
2minutes 41-50 seconds	7	23.5	
2minutes 51 sec-3 min	4	13.3	
3 minutes 00-20 seconds	6	20	
Total	30	100.0	

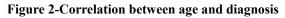

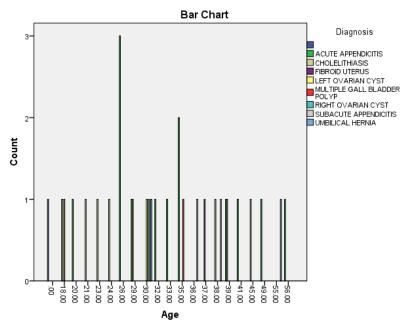

www.jchr.org

JCHR (2024) 14(2), 2966-2972 | ISSN:2251-6727



Table 5: Distribution Of Patients Intraoperative Data

		N=30	Р	
Heart rate (beats/min)	Before intubation	79.9±4.2	0.344	_
	After intubation	86.6±4.3	0.155	_
	Before insufflation	81±4.1	0.039	_
	After insufflation	89±3.6	< 0.001	_
	% of change during insufflation	10±3.7	0.045	_
	After table tilting	84.5±4.6	< 0.001	_
	After desufflation	80±4.7	0.848	_
	After intubation	84±4.1	0.010	
Mean arterial pressure (mmHg)	Before intubation	88.2±3.1 0.465		
	After intubation	92.5±3.1	0.263	
	Before insufflation	86.6±3.3	0.142	_
	After insufflation	89.5±3.7	0.023	_
	% of change during insufflation	3.4±1.12	2.75±1.43	0.005
	After table tilting	84.2±4.6	84.1±3.3	0.751
	After desufflation	85.1±4.4	83.7±3.4	0.003
	After intubation	87.9±3.9	87.3±3	0.241
Operative field visibility scoring	Scores	3 (4.4%)	5 (7.5%)	0.609
		23 (33.8%)	28 (41.8%)	
		27 (39.7%)	22 (32.8%)	
		15 (22.1%)	12 (17.9%)	
	Median (IQR) of score	4 [3-4]	4 [3-4]	0.238
Operative time (min)		27±6.7	29.4±8.3	0.068

Table 6- Sugammadex Dose Requirement for Different Twitch Responses before Reversal

Twitch Response Before Reversal	Sugammadex Dose	P Value
Post tetanic Count	2.35±0.98	<0.0001
Train-of-four count 1,2 or 3	2.01±1.22	
Train-of-four ratio <0.4	1.29±0.67	
Train-of-four ratio <0.4	0.90±0.60	<0.0001
Train-of-four count <2*	2.30±1.18	
Train-of-four count >2*	1.24±0.83	

Discussion

Laparoscopic surgeries are becoming more accepted worldwide. In comparison with laparotomy, laparoscopic surgeries are minimally invasive, with less intraoperative blood loss, mild postoperative pain and faster recovery.^{13,14} But artificial pneumoperitoneum created during laparoscopy causes high intraabdominal pressure which leads to hemodynamic instability which includes increased afterload and preload, reduced cardiac output, arrhythmia and increased blood pressure, associated with ventilatory complications which includes increased airway pressure, hypercarbia, atelectasis.¹³

Use of deep neuromuscular blockade in laparoscopic surgeries reduces pneumoperitoneum pressure which improves surgical field, reduces pneumoperitoneum induced peri-operative pain, inhibition of stress

www.jchr.org

JCHR (2024) 14(2), 2966-2972 | ISSN:2251-6727



responses and improves postoperative outcome.¹⁵⁻¹⁸ But significant disadvantage of application of deep neuromuscular block is high incidence of postoperative residual curarisation.¹⁹ Residual muscle relaxation may cause airway obstruction , respiratory depression, aspiration pneumonia and hypoxemia.²⁰

Cholinesterase inhibitors like neostigmine is commonly used for reversal of neuromuscular blockade but their effectiveness is limited in procedures where deep neuromuscular blockade is required due to risk of residual paralysis.

Sugammadex is a modified gamma-cyclodextrin, it encapsulates rocuronium and other aminosteroid nondepolarizing neuromuscular blocking agents creating a stable complex, removed by glomeruli, bypassing the hepatobiliary metabolic pathway.²¹Because of its unique antagonistic mechanism and metabolic pathway, it has faster reversal speed and efficacy with minimum side effecs.²² It also optimizes the surgical field of vision, lessens the surgical time, lessens the cardiopulmonary complication, reduced hospital stay and better prognosis. Sugammadex gives rapid reversal and better outcome in reversing the deep neuromuscular block induced by rocuronium than the commonly used neostigmine.²³⁻²⁶ It also causes better recovery of gastrointestinal motility compared to glycopyrrolate and neostigmine mixture.²⁷ Paients receiving sugammadex recovered 3.4 times faster than those receiving sugammadex.28 Most common side effects are nausea, vomiting ,dysgeusia, transient hypotension, movement before the end of anaesthesia.²⁹There is also possible risk of QT interval prolongation.³⁰ The dose of sugammadex should be based on actual body weight of the individual.^{31,32} The recommended dose of sugammadex is 4mg/kg IV for deep neuromuscular block (If PTC 1-2) and 2mg/kg IV (if TOFC ≥ 2).³³ If large single dose of rocuronium 1.2 mg/kg IV is used, or if NMB is enquired to be reversed within 3 minutes, then sugammadex is given as 16mg/kg IV. If lower the recommended dose is used, there are chances of recurrence of NMB.34,35

Conclusion

Laparoscopic cholecystectomy under DNMB and using LAIP is feasible and safe with a minimal failure rate and high surgeons' satisfaction. The applied DNMB/LAIP improved surgical outcomes with a reduction of the incidence and severity of STP. Sugammadex hastened the recovery of DNMB 3.2 times that of rocuronium - induced recovery of CNMB and is advocated as a reversal agent for this procedure.

References

- [1] Hatzinger M et al. Hans Christian Jacobaeus: inventor of human laparoscopy and thoracoscopy. J Endourol 2006; 20: 848–850.
- [2] Litynski GS. Raoul Palmer, World War II, and transabdominal coelioscopy. Laparoscopy extends into gynecology. JSLS 1997; 1: 289–92.
- [3] Mulier J, Dillemans B, Van Cauwenberge S. Impact of the patient's body position on the intraabdominal workspace during laparoscopic surgery. SurgEndosc. 2010; 24: 1398–1402.
- [4] Strang CM, Freden F, Maripuu E et al. Improved ventilation-perfusion matching with increasing abdominal pressure during CO₂pneumoperitoneum in pigs. Acta Anaesthesiol Scand 2011; 55: 887–96.
- [5] Dexter SP, Vucevic M, Gibson J, McMahon MJ. Hemodynamic consequences of high- and lowpressure capnoperitoneum during laparoscopic cholecystectomy. SurgEndosc 1999; 13: 376–81.
- [6] The Stockholm revision. Acta Anaesthesiol Scand 2007; 51:789–808.
- [7] Ali HH, Utting JE, Gray C. Stimulus
- frequency in the detection of neuromuscular block in humans. Br J Anaesth 1970; 42: 967–78.
- [8] Meistelman C, Plaud B, Donati F. Rocuronium neuromuscular blockade at the adductor muscles of the larynx and adductor pollicis in humans. Can J Anaesth 1992; 39: 665–9.
- [9] Hemmerling TM, Donati F. Neuromuscular blockade at the larynx, the diaphragm and the corrugator supercilii muscle: a review. Can J Anaesth 2003; 50: 779–94.
- [10] Cantineau JP, Porte F, d'Honneur G, Duvaldestin P. Neuromuscular effects of rocuronium on the diaphragm and adductor pollicis muscles in anesthetized patients. Anesthesiology 1994; 81: 585–90.
- [11] Blobner M, Frick CG, Stäuble RB et al. Neuromuscular blockade improves surgical conditions. SurgEndosc 2015; 29: 627–36.
- [12] Dubois PE, Putz L, Jamart J et al. Deep neuromuscular block improves surgical conditions during laparoscopic hysterectomy: a randomised controlled trial. Eur J Anaesthesiol 2014; 31: 1–7.
- [13] Oti C, Mahendran M, Sabir N. Anaesthesia for laparoscopic surgery. Br J Hosp Med (Lond).

www.jchr.org

JCHR (2024) 14(2), 2966-2972 | ISSN:2251-6727



2016;77(1):24–28. doi:10.12968/hmed.2016.77.1.24

- [14] Atkinson TM, Giraud GD, Togioka BM, Jones DB, Cigarroa JE. Cardiovascular and ventilatory consequences of laparoscopic surgery. Circulation. 2017;135(7):700–710. doi:10.1161/ CIRCULATIONAHA.116.023262
- [15] Fuchs-Buder T, Schmartz D, Baumann C, et al. Deep neuromuscular blockade improves surgical conditions during gastric bypass surgery for morbid obesity: a randomised controlled trial. Eur J Anaesthesiol. 2019;36(7):486–493. doi:10.1097/EJA.00000000000996
- [16] Raval AD, Deshpande S, Rabar S, et al. Does deep neuromuscular blockade during laparoscopy procedures change patient, surgical, and healthcare resource outcomes? A systematic review and metaanalysis of randomized controlled trials. PLoS One. 2020;15(4):e0231452.

doi:10.1371/journal.pone.0231452

- [17] Koo BW, Oh AY, Ryu JH, et al. Effects of deep neuromuscular blockade on the stress response during laparoscopic gastrectomy randomized controlled trials. Sci Rep. 2019;9(1):12411. doi:10.1038/s41598-019-48919-2
- [18] Cho YJ, Paik H, Jeong SY, et al. Lower intraabdominal pressure has no cardiopulmonary benefits during laparoscopic colorectal surgery: a double-blind, randomized controlled trial. Surg Endosc. 2018;32(11):4533–4542. doi:10.1007/s00464-018-6204-2
- [19] Raval AD, Uyei J, Karabis A, Bash LD, Brull SJ. Incidence of residual neuromuscular blockade and use of neuromuscular blocking agents with or without antagonists: a systematic review and metaanalysis of randomized controlled trials. J Clin Anesth. 2020;64:109818. doi:10.1016/j.jclinane.2020.109818
- [20] Bronsert MR, Henderson WG, Monk TG, et al. Intermediateacting nondepolarizing neuromuscular blocking agents and risk of postoperative 30-day morbidity and mortality, and long-term survival. Anesth Analg. 2017;124(5):1476–1483. doi:10.1213/ANE.000000000001848
- [21] Kovac AL. Sugammadex: the first selective binding reversal agent for neuromuscular block. J Clin Anesthes. (2009) 21:444–53.
- [22] Karalapillai D, Kaufman M, Weinberg L. Sugammadex. Crit Care Resusc. 2013;15(1):57–62.

- [23] Bartels K, Hunter JM. Neostigmine versus sugammadex: the tide may be turning, but we still need to navigate the winds. Br J Anaesth. 2020;124(5):504–507. doi:10.1016/j.bja.2020.02.021
- [24] Krause M, McWilliams SK, Bullard KJ, et al. Neostigmine versus sugammadex for reversal of neuromuscular blockade and effects on reintubation for respiratory failure or newly initiated noninvasive ventilation: an interrupted time series design. Anesth Analg. 2020;131(1):141–151. doi:10.1213/ANE.000000000004505
- [25] Carron M, Zarantonello F, Tellaroli P, Ori C. Efficacy and safety of sugammadex compared to neostigmine for reversal of neuromuscular blockade: a meta-analysis of randomized controlled trials. J Clin Anesth. 2016;35:1–12. doi:10.1016/j.jclinane.2016.06.018
- [26] Hristovska AM, Duch P, Allingstrup M, Afshari A. Efficacy and safety of sugammadex versus neostigmine in reversing neuromuscular blockade in adults. Cochrane Database Syst Rev. 2017;8: CD012763
- [27] An J, Noh H, Kim E, Lee J, Woo K, Kim H. Neuromuscular blockade reversal with sugammadex versus pyridostigmine/glycopyrrolate in laparoscopic cholecystectomy: a randomized trial of effects on postoperative gastrointestinal motility. Korean J Anesthesiol. 2020;73(2):137– 144. doi:10.4097/kja.19360
- [28] Geldner G, Niskanen M, Laurila P, et al. A randomised controlled trial comparing sugammadex and neostigmine at different depths of neuromuscular blockade in patients undergoing laparoscopic surgery. Anaesthesia. 2012;67(9):991–998. doi:10.1111/j.1365-2044.2012.07197.x
- [29] Tobias JD, Thomas M. Current evidence for the use of sugammadex in children. Paediatr Anaesth. 2017;27(2):118–125. doi:10.1111/pan.13050
- [30] Cammu G, De Kam PJ, Demeyer I, et al. Safety and tolerability of single intravenous doses of sugammadex administered simultaneously with rocuronium or vecuronium in healthy volunteers. Br J Anaesth. 2008;100(3):373–379. doi:10.1093/bja/aem402
- [31] Thompson CA. Sugammadex approved to reverse NMBA effects. Am J Health Syst Pharm. 2016;73(3):100. doi:10.2146/news160009

www.jchr.org

JCHR (2024) 14(2), 2966-2972 | ISSN:2251-6727

- [32] Mirakhur RK. Sugammadex in clinical practice. Anaesthesia. 2009;64(Suppl 1):45–54.
- [33] Kopman AF. Neostigmine versus sugammadex: which, when, and how much? Anesthesiology. 2010;113(5):1010–1011. doi:10.1097/ALN.0b013e3181f41847
- [34] Asztalos L, Szabo-Maak Z, Gajdos A, et al. Reversal of vecuroniuminduced neuromuscular blockade with low-dose sugammadex at trainoffour count of four: a randomized controlled trial. Anesthesiology. 2017;127(3):441–449. doi:10.1097/ALN.000000000001744
- [35] De Boer HD, Carlos RV, Brull SJ. Is lower-dose sugammadex a cost-saving strategy for reversal of deep neuromuscular block? Facts and fiction. BMC Anesthesiol. 2018;18(1):159. doi:10.1186/s12871-018-0605-6